\* ARTERIES \*

Figure 40.3 Label the arteries supplying the right side of the neck and head. (Note that the clavicle has been removed.)



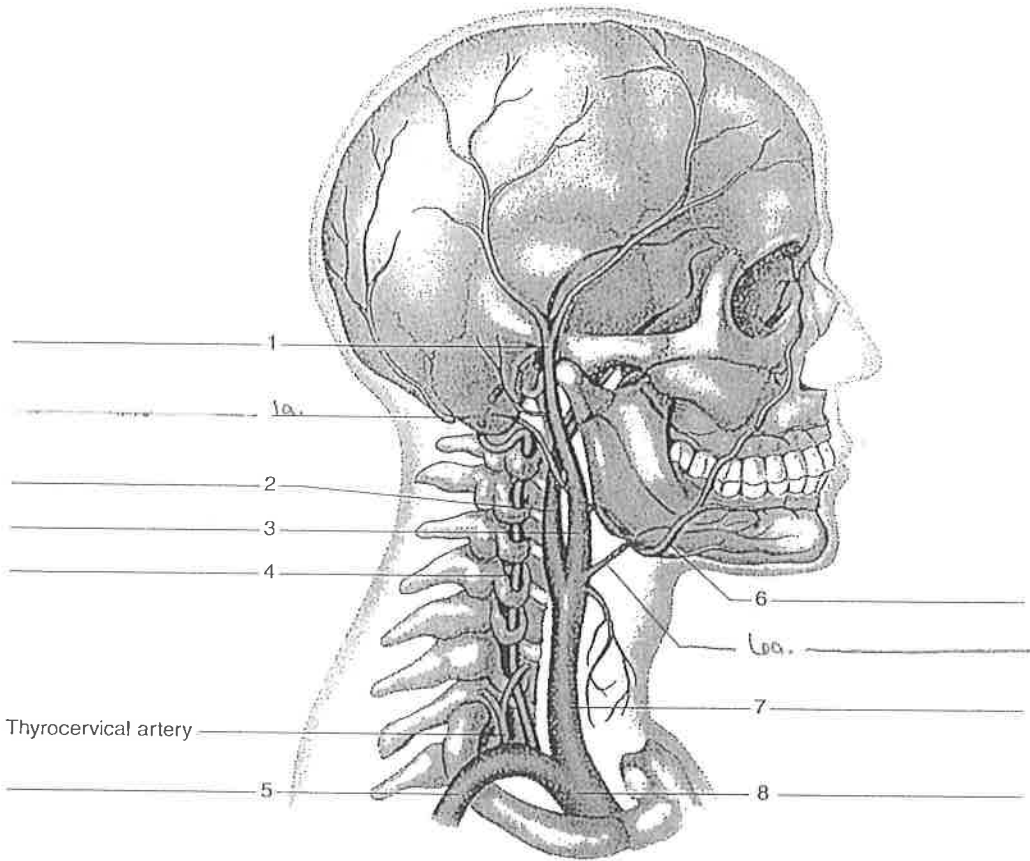

\* VEINS \*

Figure 40.6 Label the major veins associated with the head and neck. (Note that the clavicle has been removed.)

