Muscles that Move the Pectoral Girdle and Arm

Label and Color the following:

- | | | |
|---|--|---|
| <input type="checkbox"/> Trapezius | <input type="checkbox"/> Teres major | <input type="checkbox"/> Infraspinatus |
| <input type="checkbox"/> Levator scapulae | <input type="checkbox"/> Teres minor | <input type="checkbox"/> Deltoid |
| <input type="checkbox"/> Rhomboid major | <input type="checkbox"/> Supraspinatus | <input type="checkbox"/> Latissimus dorsi |



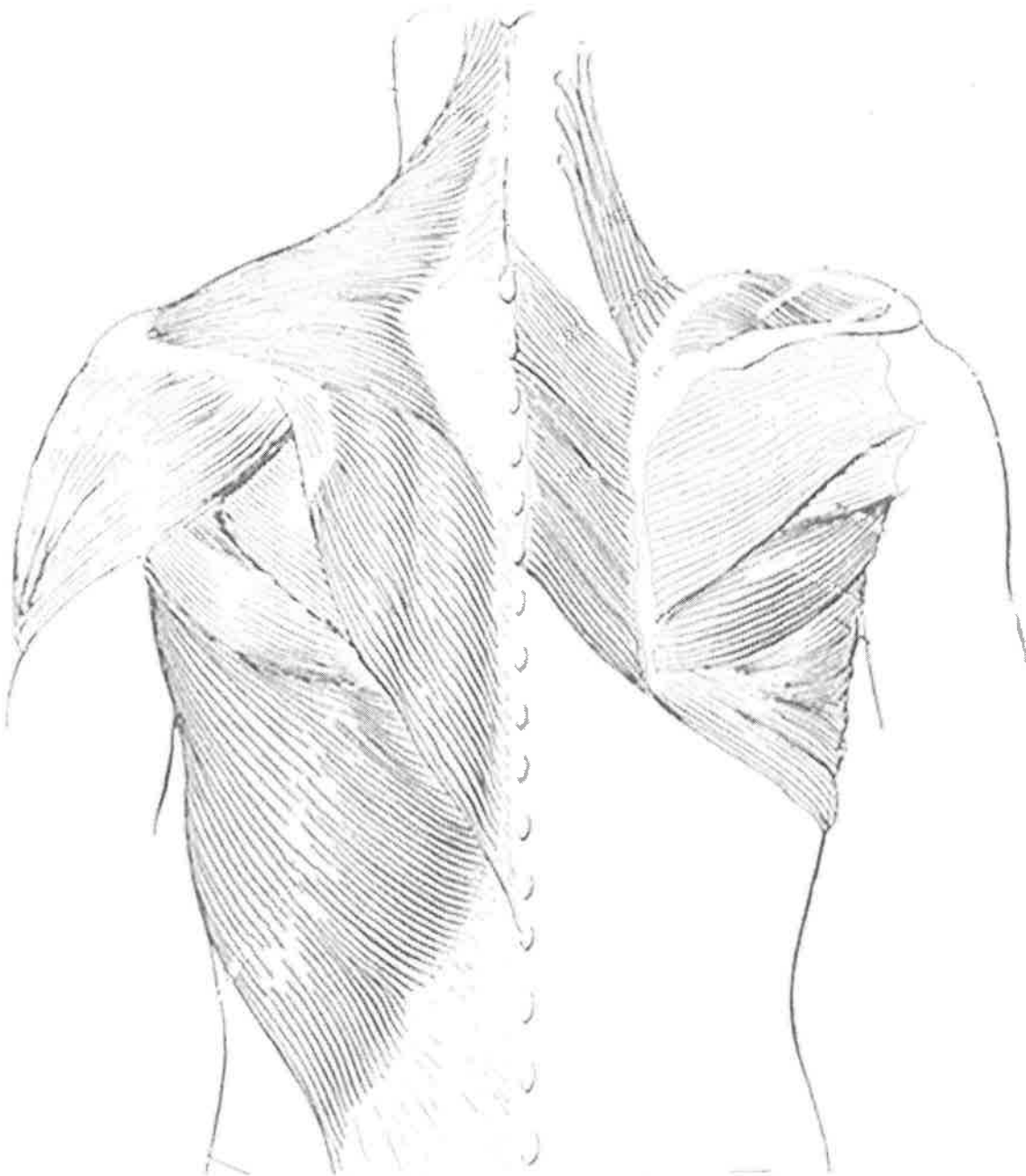

Label and Color the following:

Serratus anterior

Pectoralis major

Pectoralis minor

Deltoid

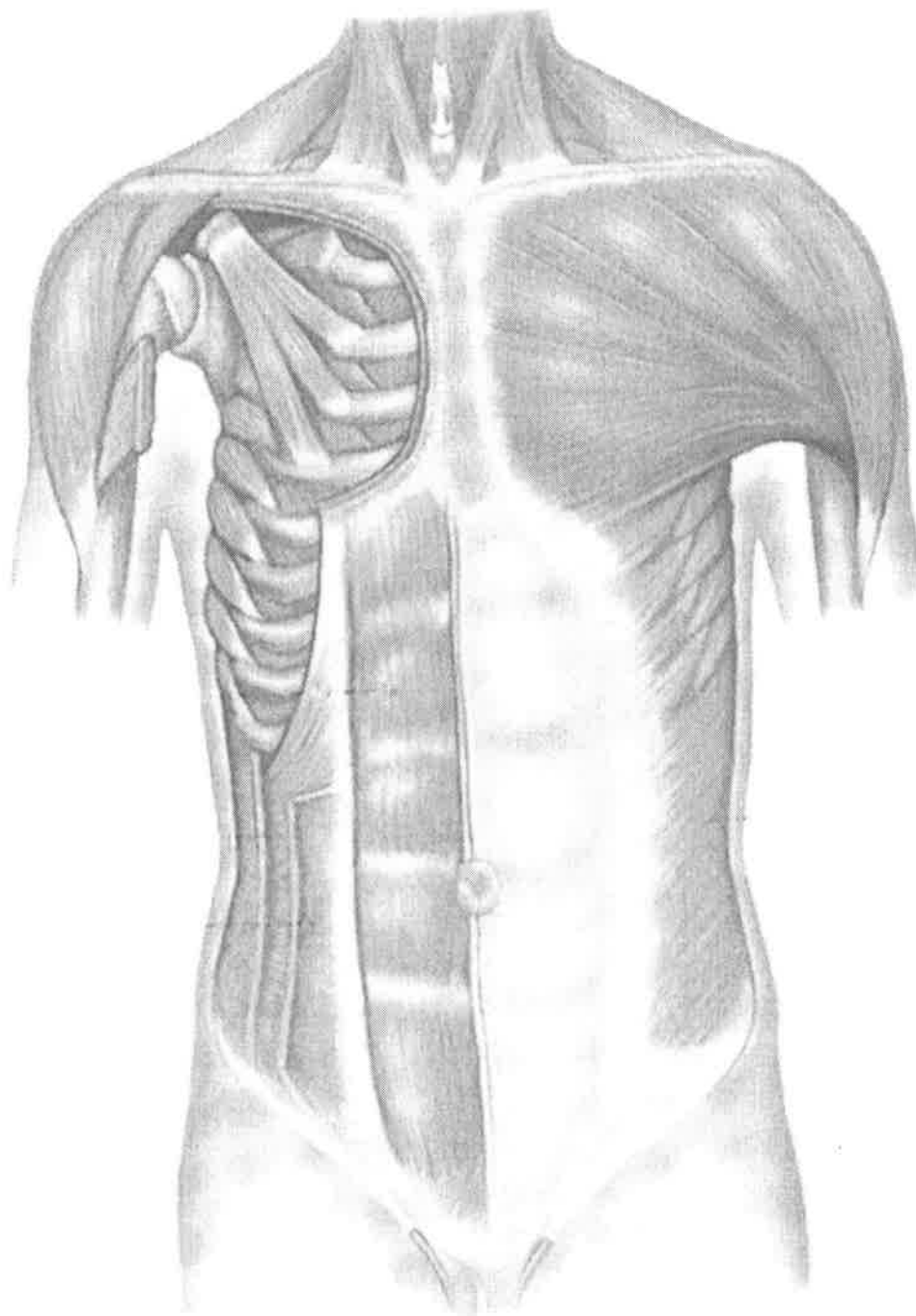

Figure 21.1 Label the muscles of the posterior shoulder. Superficial muscles are illustrated on the left side and deep muscles on the right side.

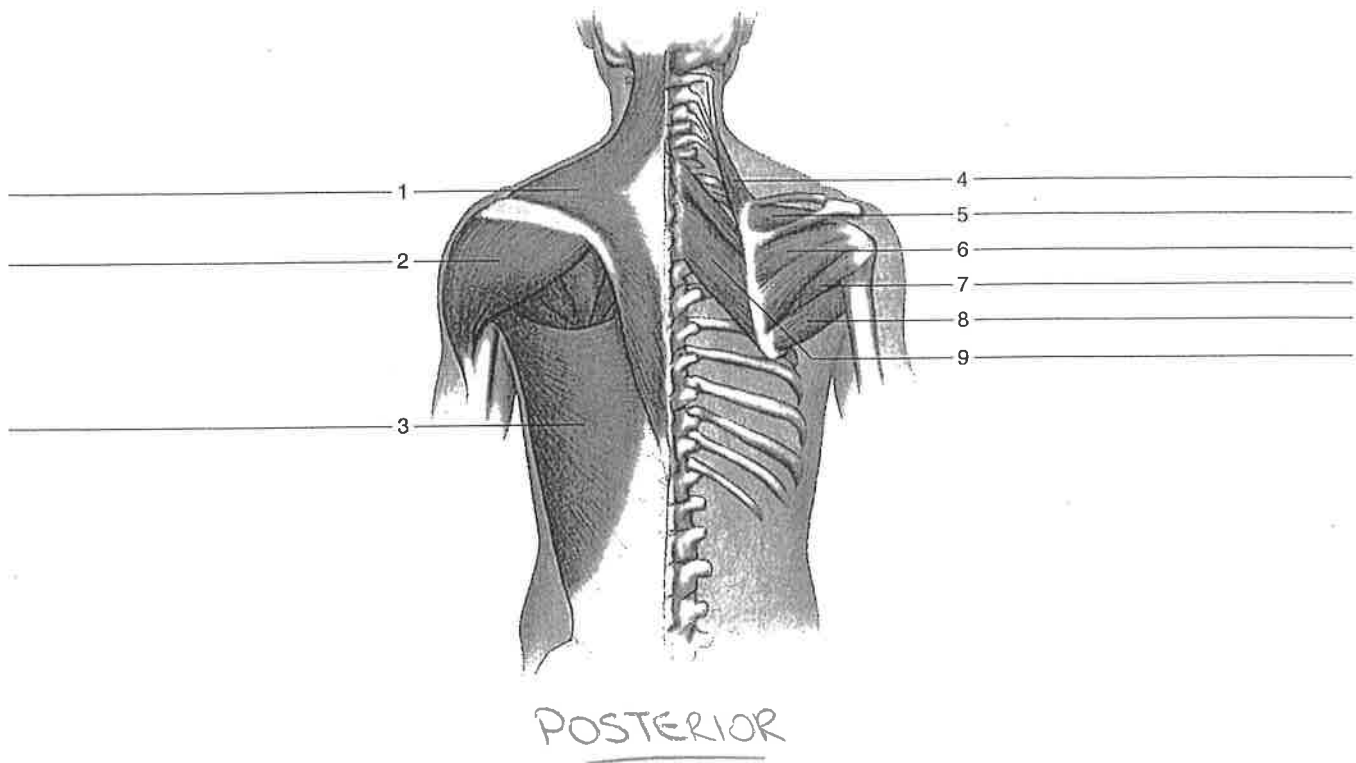

Figure 21.2 Label the muscles of the anterior chest. Superficial muscles are illustrated on the left side and deep muscles on the right side.

