

KEY TO FIGURE IV-9

- | | |
|-----------------------------------|-----------------------------------|
| 1. posterior superior iliac spine | 8. iliac crest |
| 2. posterior inferior iliac spine | 9. <i>Ilium</i> |
| 3. greater sciatic notch | 10. anterior superior iliac spine |
| 5. <i>Ischium</i> | 11. anterior inferior iliac spine |
| | 14. acetabulum |
| | 19. <i>Pubis</i> |
| | 20. ischial tuberosity |

Color

Ilium

Ischium

Pubis

(separated by the dashed lines)

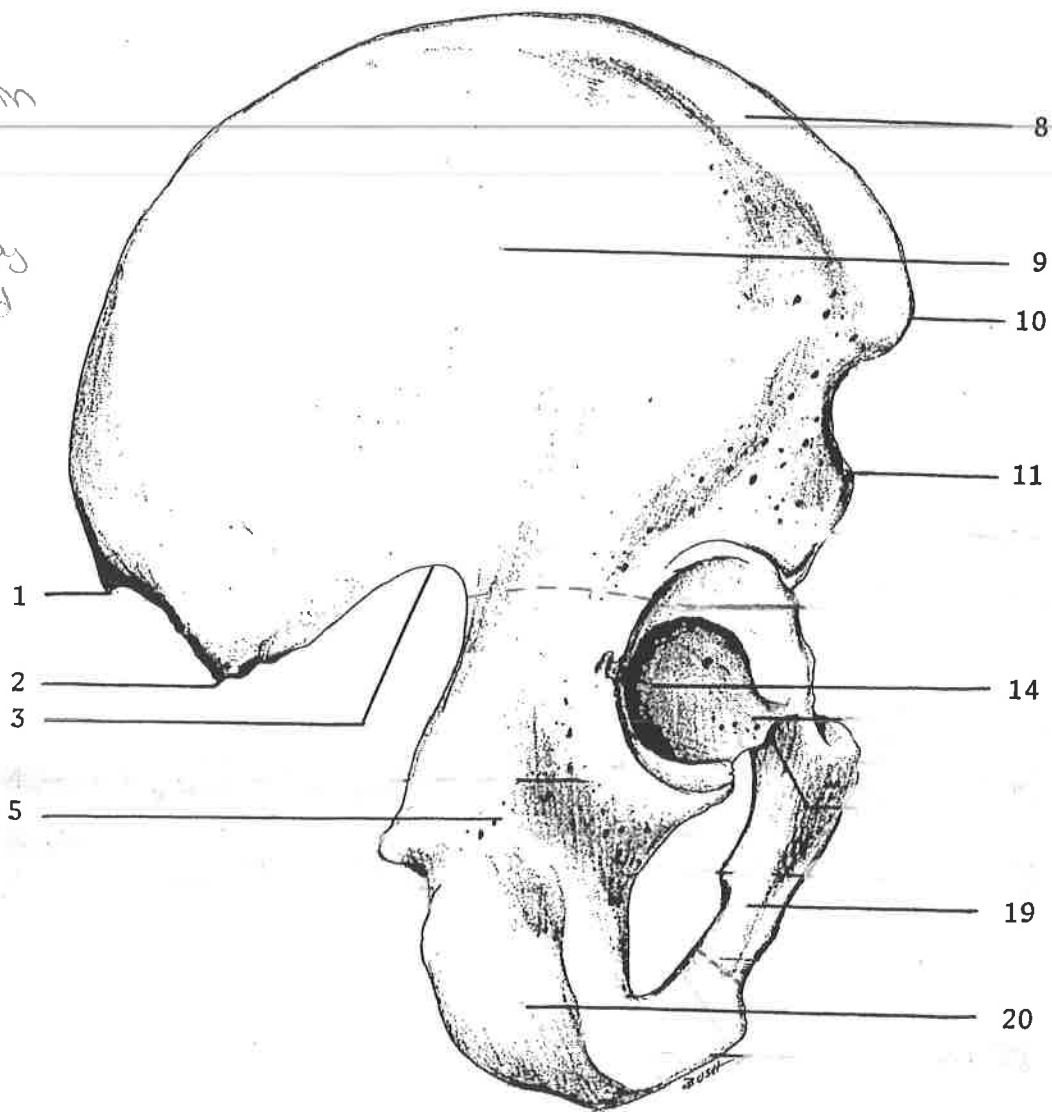

Figure IV-9: Lateral View of the Right Os Coxa

KEY TO FIGURE IV-10



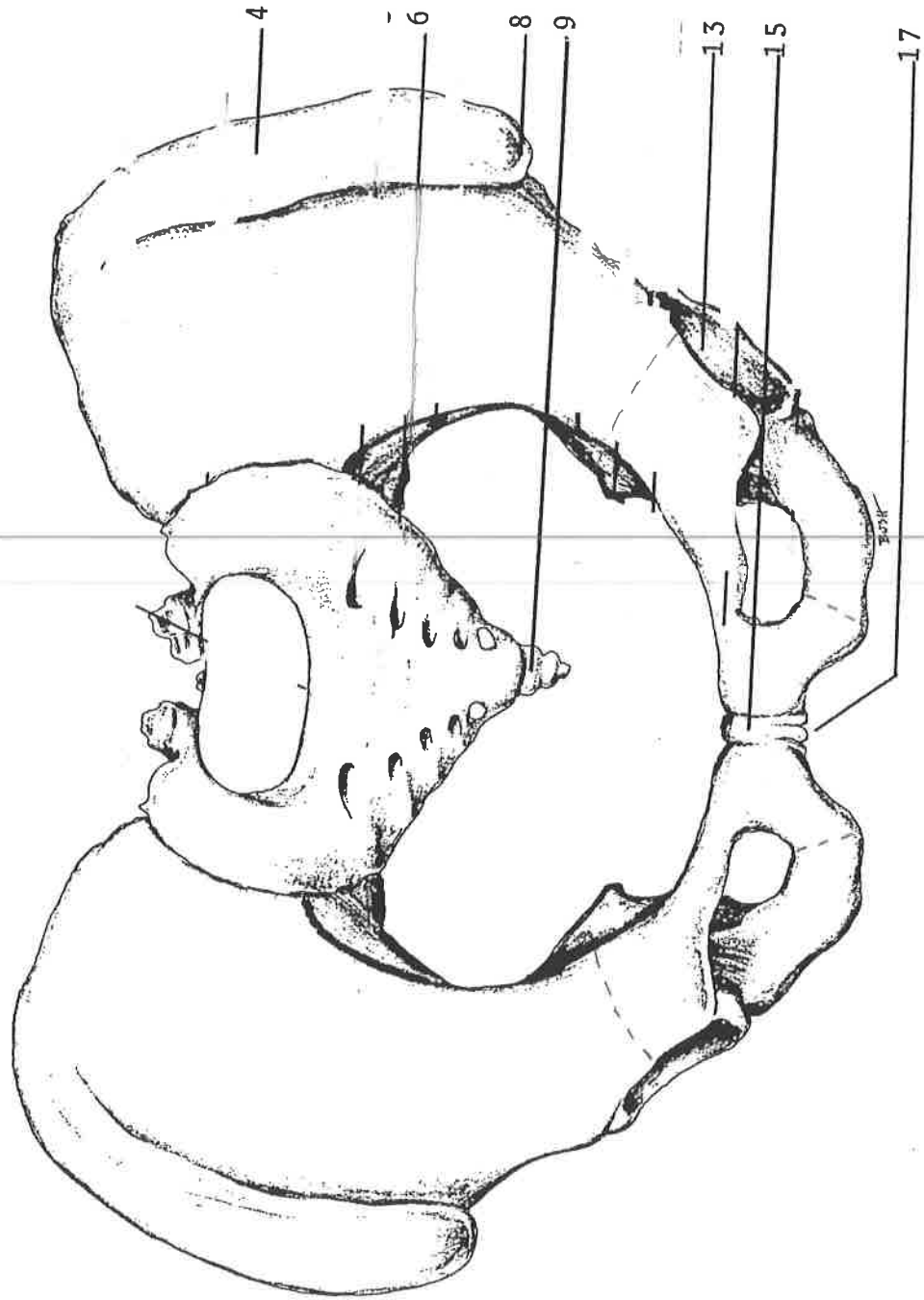

4. iliac crest

6. sacrum

8. anterior superior iliac spine

9. coccyx

13. acetabulum

15. pubic symphysis

17. pubic arch

Color

□ Ilium

□ Ischium

□ Pubis

(separated by dashed lines)

Figure IV-10: The Female Pelvis

Pelvic Girdle

Letter	Name of Bone
A	
B	
C	
D	
E	
F	
G	
H	
I	